Scientific Research & Studies Center-Faculty of Science- Zagazig

University- Egypt

Biochemistry Letters

Journal home page:



Influence of Propolis, Nigella sativa on toxicity induced by Chlorpyrifos administration in

adult male albino rats.

Shimaa Hamed Ameen¹, Akaber T. Keshta², Samaa Salah Abd-Elfatah³

1 Forensic Medicine and Clinical Toxicology Department, Faculty of Medicine, Zagazig University, Egypt.

2 Lecture of biochemistry, Chemistry department, Faculty of Science, Zagazig University, Egypt.

3 Anatomy Department, Faculty of Medicine, Zagazig University, Egypt.

ARTICLE INFO

ABSTRACT

Article history: Received 6/2016 Accepted 7/2016 Keywords: Propolis, Nigella Sativa, Chlorpyrifos, Oxidative stress.	Background: Chlorpyrifos (CPF) is one of the most widely used Organophosphates (OPs) insecticides in agriculture and public health. Natural products (Propolis and Nigella Sativa) are a promising source for the discovery of new pharmaceuticals. <i>Aim</i> : The present study was an attempt to evaluate the benefits of Propolis and Nigella Sativa alone and in combination against toxicity induced by Chlorpyrifos in on lung and heart tissues of adult male albino rats. <i>Materials & Methods:</i> 54 adult male albino rats were equally divided into 9 groups as following: Group I (negative control group); Group II: received the solvent. Group III (Propolis treated group): in which each rat received orally Propolis only rats (400mg/kg body weight) dissolved in corn oil. Group IV (Nigella Sativa oil treated group) each rat received orally Nigella Sativa oil (100 mg/kg) dissolved in corn oil. Group V: (Propolis and Nigella Sativa treated group). Group VI (CPF treated group): rats gavaged orally CPF at a daily dose of 6.75 mg/kg (1/20 of the oral LD50 of CPF (135mg/kg) dissolved in corn. Group 7 (CPF and Propolis treated group): rats gavaged orally Propolis before CPF administration. Group 8 (CPF and Nigella Sativa oil treated group) the rats gavaged orally Nigella Sativa before CPF. Group 9 (CPF, Nigella Sativa oil and Propolis treated group). <i>Results:</i> Chlorpyrifos induced a highly significant increase in lactate dehydrogenase, creatine kinase activities, elevation of Galctin-3 and troponin levels, and a significant reduction in acetylcholine esterase activity. All these alterations were confirmed histopathologically in lung and heart tissues, where Chlorpyrifos induced myocardial necrosis, muscular hyalinosis, bronchopneumonia and bronchitis. Meanwhile, Propolis and Nigella Sativa showed a protective action against Chlorpyrifos toxic effects especially when used in combination. <i>Conclusion:</i> It can be concluded that Propolis and Nigella Sativa had an ameliorating effect against this toxicity induced in adult albino rats.

INTRODUCTION

Pesticides intended for agricultural and other domestic practices not only produce adverse biological effects against the target species but also have the potential to affect the health of non-target species including human being ⁽¹⁾. Several organophosphorus insecticides are widely used in various purposes. The unavoidable increased use of many new pesticides may cause great hazards to the living organisms, carelessly or wrongly application lead to pollution for the total ecosystem) i.e., air, earth, plant, water, animal and human ecosystem). A considerable numbers of these pesticides were reported to have acute, chronic, histopathologic and teratogenic activities ⁽²⁾. Organophosphates (class of insectsides) have a cumulative toxic effect to wildlife, so multiple exposures to the chemicals amplify the toxicity

Corresponding Author: Akaber Tarek Keshta, Biochemistry Division, Chemistry department, Faculty of Science, Zagazig University, Egypt. Email: at_keshta2004@yahoo.com, Phone: 01221486242



⁽³⁾. Chlorpyrifos, [O,O-diethyl O-(3,5,6-trichloro-2-pyridinyl)-phosphorothioate], is a broadspectrum. chlorinated organophosphate insecticide that was first registered in 1965 to control foliage- and soil-borne insect pests on a variety of food and feed crops ⁽⁴⁾. The chief mechanism of action of OP pesticides is via the inhibition of neuronal cholinesterase, a key enzyme that is involved in neurotransmission $^{(5)}$. Acetyl-cholinesterase (AChE), hydrolyses acetylcholine (ACh) in cholinergic synapses and at neuromuscular junctions ⁽⁶⁾, this results in the accumulation of ACh in the synapses which in hyperactivity in turn induces cholinergic pathways. Besides, CPF elicits a number of other including effects hepatic dysfunction. immunological abnormalities, embryotoxicity, genotoxicity, teratogenicity, neurochemical, and neurobehavioral changes ⁽⁷⁾. The following signs and symptoms (weakness, headache, dizziness, visual disturbances, increased salivation, increased lacrimation, nausea, vomiting, lack of appetite, stomachache, restlessness or increased excitement, myosis, bronchial spasms, diarrhea, sweating, bradycardia, hypertonia, tremors, chest pain, difficult respiration, cyanosis of the mucous membrane, generalized convulsions, psychic disturbances, edema of lung, coma) are observed after CPF exposure ⁽⁸⁾. Nature produces an array of antioxidants to prevent free radical formation or to limit their damaging effects in the cell. Propolis or bee glue is a resinous product, collected by honey bees from plant exudates and mixed with wax and bee enzymes. It contains more than 160 constituents ^(9, 10). Propolis has several biological and pharmacological antimicrobial (11) properties. antias inflammatory ⁽¹²⁾, antioxidant ^(13–16), antiparasitic ⁽¹⁷⁾, immune modularity and immune stimulant effects and it increases the percentage of protected animals suggesting its use in vaccines as an adjuvant ^(18,19). Also, Nigella sativa commonly known as black seed or black cumin, are used in folk (herbal) medicine all over the world for the treatment and prevention of a number of diseases and conditions that include asthma. diarrhoea and dyslipidaemia. The seeds/oil has anti-inflammatory, analgesic, antipyretic, antimicrobial and antineoplastic activity⁽²⁰⁾. Therefore, the present study was

aimed to elucidate the possible ameliorating role of Propolis and Nigella sativa oil in alleviating the toxic effects of Chlorpyrifos when administered to male rats separately and combinations to adult male albino rats.

Materials and Methods:

Materials:

Chemicals: Chlorpyrifos powder (CPF) obtained from Sigma, Aldrich, Germany imported by Cairo Chemical Company. Propolis obtained from Martinez Nieto, S.A., Cartagena, Spain as capsules, each capsule contains 400mg of purified Propolis. *Nigella Sativa* oil be obtained from PHARCO pharmaceutics as capsules, each capsule contains 400mg.

Animals: 54 adult male Swiss albino rats, each weighed 150 to 200 g were housed at the experimental animal house of the Faculty of Medicine, Zagazig University. The animals were maintained in controlled environment of temperature, humidity and light. They were fed on a commercial standard diet and tap water *ad libitum*.

Experimental design: 54 adult male albino rats were equally divided into 9 groups (6 rats / each group) as following: Group I (negative control group); these rats received only regular diet and tap water for 12 weeks to measure the basic parameters. Group II (solvent control group): each rat gavaged orally with 1 ml corn oil once daily for 12 weeks. Group III (Propolis treated group): in which rats gavaged orally Propolis (400mg/kg body weight) dissolved in corn oil, once daily for 12 weeks⁽²¹⁾. Group IV (Nigella Sativa oil treated group): rats gavaged orally with Nigella Sativa oil (100 mg/kg) dissolved in corn oil, once daily for 12 weeks $^{(22)}$. Group V (Propolis and Nigella Sativa treated group): each rat was given both chemicals by the same manner mentioned above. Group VI (CPF treated group) rats were gavaged orally with CPF at a daily dose of 6.75 mg/kg (1/20 of the oral LD50 of CPF (135mg/kg)) ⁽²³⁾ dissolved in corn oil for 12 weeks. Group VII (CPF and Propolis treated group): rats received orally Propolis (400 mg/kg body weight) before CPF (6.75 mg/kg body weight) once daily for 12 weeks. Group VIII (CPF and Nigella Sativa oil treated group: in which, rats gavaged orally with Nigella Sativa oil (100mg/kg body weight) before CPF (6.75 mg/kg body weight) once daily for 12 weeks. And, *Group XI (CPF, Nigella Sativa oil and Propolis treated group):* rats gavaged orally with *Nigella Sativa* oil (100mg/kg body weight) and Propolis (400 mg/kg body weight) before CPF (6.75 mg/kg body weight) once daily for 12 weeks. At the end of the experiment, blood samples and tissues were collected from rats for biochemical and histopathological studies.

Methods:

(A) Biochemical study:

1- Assessment of acetylecholine esterase (AchE): Acetylcholinesterase Assay was determined by biodiagnostic kit (Biodiagnositc Company, Dokki, Giza, Egypt), according to the method of Ellman *et al.*, ⁽²⁴⁾.

2- Assessment of lactate dehydrogenase activity (*LDH*): LDH activity was measured through the decrease in NADPH concentration according to **Bergmeyer**, ⁽²⁵⁾ method.

3- Assessment of creatine kinase-MB (CK-MB): CK activity was measured in the presence of an antibody to CK-M monomer according to Wu and Bowers, ⁽²⁶⁾ method.

4- Assessment of Galctin-3 (Gal-3) levels in serum: Gal- 3 level was determined by using a sandwich Enzyme –linked Immunosorbant Assay Kit method, according to the method of Christenson et al., ⁽²⁷⁾.

5- Assessment of Serum Troponin T (TnT): Troponin T (TnT) level was determined by using a sandwich Enzyme –linked Immunosorbant Assay Kit method (Cloud- Clone Crop), according to the method of **Zhang** *et al.*, ⁽²⁸⁾.

(B)Histopathological study: for histopathological examination, the lung and heart tissues were dissected, and the tissue samples were fixed in formalin solution for 24 h, processed using a graded ethanol series, and embedded in paraffin. The paraffin sections were cut into 5 mm thick slices and stained with hematoxylin and eosin and then examined microscopically according to Lillie, ⁽²⁹⁾ method.

Statistical Analysis: Statistical analysis was performed using SPSS software II version 14 ⁽³⁰⁾. The effect of each parameter was assessed using the one way analysis of variance. Individual differences between groups were examined using Dunnett's test and those at p < 0.05 were considered statistically significant.

Results

The biochemical and histological results of the first five groups [Group I, II, III, IV, and V] showed no statistically significant differences between them, so we used the results of the control group to compare it with the results of the remaining groups [VI, VII, VIII, and IX].

(A) Biochemical results:

Effect on Acetylecholine esterase (AchE) activity: The AchE activity was found to be 362.1 ± 40.5 (U/L) in negative control group. This activity was significantly reduced in Group VI (CPF treated group)" to 154.2 ± 5.0 by 57.4%, (p<0.001). Meanwhile, AChE activity was 225.0±12.2, elevated to 199.0±6.6, and 278.1±19.3 by 45.9%, 29.1%, and 80.4%; in Group VII (CPF and Propolis treated group), Group VIII (CPF and Nigella Sativa oil treated group ", and Group IX (CPF, Nigella Sativa oil and Propolis treated group); respectively, (p<0.01), compared to group VI, table (1).

Effect on Lactate dehydrogenase activity (LDH) activity: LDH activity was extremely significant increased from 234.2 ± 19.1 in group I to 3498.7 ± 239.9 (U/L) in group VI by 1393.8%; (p<0.001). This activity was significantly decreased in group VII, group VIII, and group IX, to 1785.7 ± 171.4 , 2738.5 ± 255.1 , 493.6 ± 56.0 by 48.9%, 21.7%, and 85.8%; respectively, (p<0.01) compared to group VI, table (1).

Effect on Creatine kinase-MB (CK-MB) activity: CK-MB activity was found to be 59.7 ± 2.3 (UL) control group I. This activity was significantly increased in group VI to 226.1 ± 12.3 (U/L) by 278.7%, (p<0.001). This activity was reduced significantly to 117.4 ± 7.5 , 158.1 ± 16.4 , and 82.6 ± 4.7 by 48.1%, 30.1%, and 80.463.5%; in groups VII, VIII, and IX; respectively, (p<0.01), compared to group VI, table (1)

Effect on Galctin-3 (Gal-3) levels in serum: The mean values of Gal-3 levels were highly increased from 3.7 ± 0.08 (ng/ml) in control group to 18.3 ± 1.55 in group VI "CPF treated", by 394.6%, (p<0.001). These levels were significantly decreased to 10.24 ± 0.96 , 11.6 ± 1.2 , and 4.2 ± 0.15 by 44.0%, 36.6%, and 77.0%, respectively in group VII, VIII, and IX, (p<0.01) compared to group VI, table (1).

Effect on Serum Troponin T (TnT): Troponin concentrations were significantly elevated to

from 64.9 \pm 5.2 in control group I to 276.7 \pm 11.55 (pg/ml) in group VI by 326.3%. But in groups VII, VIII, and IX troponin values were decreased to be 199.3 \pm 6.2, 232.1 \pm 7.88, and 94.6 \pm 4.7 by 27.9%, 16.1%, and 65.8%; respectively, (p<0.01), compared to group VI.

(B) Histopathological results: Fig. (I) [A, B, C, D, E,] illustrated the photomicrographs of lung tissues in all studied groups. Normal Control group "I" showed normal lung tissue with the appearance of fine lace because most of the lung composed of thin-walled alveoli is (A). Chlorpyrifos treated group "VI" showed bronchopneumonia represented bv severe bronchial and interstitial inflammatory reaction, and interstitial perivascular mononuclear cells infiltrations; as the appearance of sever interstitial inflammation and fibrosis leading to alveolar collapse with emphysema of other alveoli (B). In CPF + Propolis treated group "VII", lung tissues showed an interstitial perivascular mononuclear cells infiltrations, as illustrated in (C). Also, CPF + Nigella Sativa oil treated group "VIII" showed bronchopneumonia with bronchial obliteration, (D). While, CPF +Nigella Sativa oil + Propolis treated group "IX" Lung appeared with mild interstitial pneumonia, as showed in (E). Fig. (II) [A, B, C, D, E,] showed the alterations in heart tissues in all studied groups. Control group showed normal myocardial muscles with normal arrangement of cardiac muscles (A). There were definite cardiotoxicity changes as a results of Chlorpyrifos treated group "VI", that showed sever myocardial necrosis, with leucocytic cells infiltration. Also, heart muscles appeared muscular hyalinosis, edema, and hemorrhage (B). In group "VII" CPF+ Propolis treated group, Heart showing congested blood vessel (C). CPF + Nigella Sativa treated group "VIII" heart showed minute areas of leucocvtic cells infiltration (**D**). While, CPF + Propolis + Nigella Sativa treated group "IX" heart appeared normal arrangement of cardiac muscles with few hemorrhage (E).

Discussion

Organophosphates (OPs) due to their effectiveness, low cost and easy availability are the most widely used pesticides in agricultural practices and thus pose the greatest risk among all the pesticides to mammals, as they account for more than half of all the insecticides used in the world ⁽³¹⁾. As, Chlorpyrifos "CPF"-induced toxicity in rats, the present study was carried out to investigate the biochemical and histopathological alterations in lung and heart tissues of adult male albino rats and to evaluate the protective effect of Propolis and *Nigella sativa* against the possible toxicity caused by CPF-exposure.

It was apparent from our results that oral administration of Chlorpyrifos "CPF" induced a marked increase in LDH, CK-MB activities, Gal-3, and troponin leaves compared to normal control group. While, Propolis and Nigella Sativa oil treatments (group VII, VIII, and IX) reduced significantly theses enzymes activities when they compared to group VI (CPF group). Also, CPF resulted in a marked decrease in AchE activity. Meanwhile, AChE activity was elevated in Group VII (CPF and Propolis treated group), Group VIII (CPF and Nigella Sativa oil treated group ", and Group VIX (CPF, Nigella Sativa oil and Propolis treated group), (p<0.01), compared to group VI. These changes may be due to CPF induces through multiple mechanisms (32) toxicity Primarily, CPF and other organophosphate pesticides interfere with signaling from the neurotransmitter acetylcholine ⁽³³⁾. CPF -induced toxicity results almost entirely from inhibition of neural acetyl cholinesterase by CPF and its bio-activation product, chlorpyrifos oxon ⁽³⁴⁾. CPF is bio-activated in the liver to chlorpyrifos oxon (O, O-diethyl-O-[3, 5, 6, trichloro-2-pyridinyl] phosphate) via cytochrome P-450-dependent desulfuration $^{(35)}$. The oxon is rapidly hydrolyzed to TCP (3, 5, 6,-trichloro-2pyridinol), probably by A-esterase $^{(8)}$. The oxon is 300-400 times more potent at inhibiting rat brain acetylcholinesterase than the parent compound ⁽³⁶⁾. One metabolite of chlorpyrifos, chlorpyrifospermanently binds oxon. to the enzyme acetylcholinesterase, preventing this enzyme from deactivating acetylcholine in the synapse (37).

By irreversibly inhibiting acetylcholinesterase, chlorpyrifos leads to a build-up of acetylcholine between neurons and a stronger, longer-lasting signal to the next neuron. The inhibition of the activity of cholinesterase enzymes causes an increase in the level of endogenous acetylcholine in the organism and results in its binding to muscarinic and nicotinic receptors in both the peripheral and central nervous systems (CNS) $^{(38)}$. Moreover, CPF has been reported that it was able to generate reactive oxygen species (ROS) in different tissue organs leading to the elevation in ⁽³⁹⁾. The lipid peroxidation electrophilic metabolites or radicals can readily interact with essential biomolecules, including DNA, proteins and lipids, leading to oxidative modification, hence, structural and functional alterations $^{(40)}$. CPF has been shown to impair antioxidant enzyme activities either directly or through the induction of free radicals resulting in oxidative stress ⁽⁴¹⁾. A decrease of antioxidant enzyme activities was observed after CPF-exposure in rats. ⁽⁴²⁾. CPF-induced oxidative stress, that defined as the disequilibrium between prooxidants and antioxidants in the biological systems. Once this imbalance appears, cellular macromolecules may be damaged by the predominant free radicals ⁽⁴³⁾.

Although certain compound has been tested for the detoxification of CPF, there are no previous studies that carried out to evaluate the curative effect of Propolis against CPF-toxicity that cause dysfunction of the lung and heart. On a hand, Propolis is considered as one of the most promising natural products presenting not only therapeutic action, but also a preventive one $^{(44)}$. Propolis alone tended to prevent the damage and suppressed the leakage of enzymes through cellular membranes. The primary mechanism of Propolis effect may involve the scavenging of free radicals that cause lipid peroxidation and tissue damage. The other mechanism may comprise the inhibiting effect of Propolis on the activity of xanthine oxidase, which is known to cause free radicals to be generated ⁽⁴⁵⁾. The biological effects exhibited by Propolis could be related to an overall effect of the phenolic compounds present in Propolis. It contains more than 300 compounds from different groups. It contains mostly a mixture of polyphenols, flavonoids (major ingredients), phenolic acids and their esters, caffeic acid and their esters, phenolic aldehydes and ketones; moreover, proteins, amino acids, vitamins (A, B1, B2, B3 and biotin), minerals (calcium, phosphorous, magnesium, manganese, iron, zinc, silicon,

potassium, cobalt and copper). Flavonoids and esters of phenolic acids in Propolis have been recognized as antiseptic, cytostatic, antimicrobial, antibiotic, antiviral, antifungal, antibacterial and hepato-protective ⁽⁴⁶⁾. On the other hand, the seeds of Nigella sativa contain both fixed and essential oils, proteins, alkaloids and saponin. Much of the biological activity of the seeds has been shown to be due to thymoquinone, the major component of the essential oil, but which is also present in the feed oil. The pharmacological actions of the crude extracts of the seeds (and some of its active constituents, e.g. volatile oil and thymoquinone) that have been reported include protection against nephrotoxicity and hepatotoxicity induced by either disease or chemicals ⁽⁴⁷⁾. *Nigella sativa* has a protective effect against oxidative damage in isolated rat CPF- induced. It was found that the fixed oil of Nigella sativa has both antioxidant and antieicosanoid effects greater than thymoquinone which is its active constituent ⁽⁴⁸⁾. Nigella sativa decrease lipid peroxidation and liver enzymes, and increase antioxidant defense system ⁽⁴⁹⁾. Our results are reinforced by Abbassy et al., ⁽⁵⁰⁾ who showed that, plasma cholinesterase activity of rats fed single doses of Chlorpyrifos (32 mg/kg body) was significantly reduced after 24 hours post feeding.

Also, our data were consistent with **Abd El-Aziz** *et al.*, ⁽⁵¹⁾, who reported that, Propolis and ginseng have an effective antioxidant activity against Chlorpyrifos toxicity. Chronic CPF exposure caused significant hippocampal neuron damage (neurotoxicity), especially in CA3 region and significant decrease in brain AChE activity ⁽⁵²⁾

Our histopathological findings showed that, CPF induced severe alterations in both lung and heart showing bronchopneumonia tissues. Lung represented by severe bronchial and interstitial inflammatory reaction, interstitial perivascular mononuclear cells infiltrations. Also, Lung showing severe bronchitis, and peribronchitis. And, Heart showing severs myocardial necrosis, with leucocytic cells infiltration, muscular hyalinosis, edema, and hemorrhage. These results were consistent with Razavi et al., ⁽⁵³⁾ who proved that OPs have chronic toxic effects have been accompanied with oxidative stress damages in

different organs such as cardiovascular system' Acute-duration oral exposure to CPF has been shown to cause respiratory distress resulting from cholinesterase inhibition. Following chlorpyrifos exposure due to the insecticide's ability to cause bronchochronstriction and increase mucous secretions in the airways. Heart disease may also represent a group at particular risk due to both direct cardiac effects and restriction in airway diameter. As undetermined amounts of Chlorpyrifos has been shown to cause tachycardia ⁽⁵⁴⁾. The initial response after exposure to an acetyl cholinesterase inhibitor is likely to be bradycardia because of stimulation of muscarinic receptors in the heart. When the cell membrane is damaged, varieties of enzymes normally located in the cytosol are released into the blood stream. Also, the elevation in the activity of LDH and CK-MB suggests an increase in lysosomal mobilization, cell necrosis and heart damage due to pesticide toxicity⁽⁵⁵⁾.

In this study, treatment with Propolis and Nigella sativa separately or in combination, ameliorated the lung and heart damage, especially in a combination treatment. In CPF+ Propolis treated group "VII" lung showed interstitial perivascular mononuclear cells infiltrations, and heart showed congested blood vessel. Moreover, in CPF + Nigella Sativa treated group "VIII", lung showing bronchopneumonia with bronchial obliteration, and heart showed minute areas of leucocytic cells infiltration. While, in CPF + Propolis + Nigella Sativa treated group "IX" lung showing mild interstitial pneumonia, and heart appeared normal arrangement of cardiac muscles with hemorrhage. These findings confirmed the protective effect of Propolis and Nigella Sativa.

General medicinal uses of Propolis have also been described; they include treatment of cardiovascular, blood system and respiratory disorders, and cancer, digestive tract disorders and immune system support and dermatological disorders. Propolis has been shown to stimulate various enzyme systems, cell metabolism, circulation and collagen formation ⁽⁵⁶⁾. Caffeic acid phenethyl ester (CAPE) is an active component of Propolis and has been used in traditional medicine to treat a number of diseases, CAPE treatment have been shown to protect tissues from ROS mediated oxidative stress and reduce lipid peroxidation in ischemia and toxic injuries. The antioxidant activity of CAPE is due to the presence of two hydroxyl groups in its structure ⁽⁵⁷⁾. Also, Propolis contains acid derivatives such as benzoic-4- hydroxy benzoic which improves the digestive utilization of (58) calcium. phosphorus and magnesium Therefore, the flavonoids of the Propolis can increase the activities of the antioxidant enzymes and reduce the levels of the ROS. It has also been shown that compounds isolated from of Nigella sativa seeds (including thymoguinone, carvacol, tanethole and 4-terpineol) have appreciable free radical scavenging properties ⁽⁵⁹⁾. Therefore, the antioxidant action of Nigella sativa, particularly explain thymoquinone. may its claimed usefulness in folk medicine.

Many authors agreed with our findings, Jasprica et al., ⁽⁶⁰⁾ showed that Propolis and related flavonoids exercise their activity through the scavenging of hydroxyl, superoxide free radicals and lipid peroxides. The antioxidant activities of Propolis and its polyphenolic/flavonoid components are related to their ability to chelate metal ions and scavenge singlet oxygen, superoxide anions, peroxyl radicals, hydroxyl radicals and peroxynitrite ⁽⁶¹⁾. Also, Yousef et al., ⁽⁶²⁾ showed that the treatment with isoflavones as antioxidant in combination with cypermethrin minimized its hazardous effects. Kanbura et al. ⁽⁶³⁾ found decreases in the plasma and the tissues malondialdehyde (MDA) levels and normalization the antioxidant in enzyme parameters of animals that were administered Propolis in association with propetamphos, in comparison to the group that was administered propetamphos alone.

Conclusion:

It can be concluded that, Chlorpyrifos can produce toxic effects on the lung and heart tissues of the adult male albino rats, and use of the Propolis and Nigella sativa especially in combination form can ameliorate this toxicity.

Recommendations:

1- Exposure to CPF and similar compounds should be reduced.

2- Propolis alone or in combination with *Nigella sativa* was proved to be beneficial in decreasing the levels of free radicals and increasing the activities of the antioxidant enzymes so the intake

of these natural products as supplement should be encouraged as a beneficial way to overcome the toxicity of CPF-exposure.

3- Periodical examination of occupationally exposed workers should be done.

4- The use of protective clothes is essential to minimize exposure to such chemicals during production, carriage, storage, and use.

5- Further studies on Propolis and *Nigella sativa* should be encourage.

Acknowledgement:

The authors wish to thank Departments of Forensic Medicine and Clinical Toxicology, Histology and Cell Biology and Biochemistry, Faculty of Medicine, Zagazig University. And thanks to biochemistry laboratory "Prof. Dr. Faten Zahran", faculty of science, Zagazig University.

REFERENCES

1. Sharma D., Sangha G.K. and Khera K.S., (2014): Triazophos induced oxidative stress in female albino rats. *International Journal of Advanced Research*, 2 (1), 746-754.

2. Mccopy M.A., Reily G.A.C., and O'Bcyle J.D.,

(**1989**): Carbofuran poisoning in cats. *Vet, Record.*, 134.; 10:255256.

3. Palmer W.E., Bromley P.T., and Brandenburg R.L., (2007): Wildlife & pesticides - Peanuts. North Carolina Cooperative Extension Service.

4. Deborah C.S.M.P.H., (2000): human health risk assessment chlorpyrifos. U.S. Environmental Protection Agency Office of Pesticide Programs Health Effects Division 7509C June 8,

5. Richardson R.J., Moore T.B., Kayyali U.S., Fowke J.H., and Randall J.C., (1993): Inhibition of hen brain acetylcholinesterase and Neurotoxic Esterase by chlorpyriphos in vivo and kinetics of inhibition by chlorpyriphos oxon in vitro: Application to assessment of neuropathic risk. Fundam Appl Toxicol, 20:273–279.

6. Ecobichon, D.J., (1996): Toxic effects of pesticides, in: C.D. Klaassen (Ed.), Casarett and Doull's Toxicology. The Basic Sciences of Poisons, fifth ed., McGraw-Hill, New York, pp. 643–689.

7. Gomes, J., Dawodu, A.H., Lioyd, O., Revitt, D.M., and Anilal, S.V., (1999): Hepatic injury and disturbed amino acid metabolism in mice following prolonged exposure to organophosphorus pesticides. Hum Exp Toxicol.; 18(1):33-7.

8. John F.R., and Heman A.N., (1997): Toxicological profile for chlorpyrifos: A gency for Toxic Substances and Disease Registry Division of Toxicology/Toxicology Information Branch 1600 Clifton Road NE, E-29 Atlanta, Georgia 30333.

9. Greenaway W., May J., Scaysbrook T., and Whatley F.R., (1991): Identification by gas chromatography–mass spectrometry of 150 compounds in propolis. J. Nat. Res., Part C., 46: 111–121.

10. Burdock G.A., (1998): "Review of the biological properties and toxicity of bee propolis (propolis)," Food and Chemical Toxicology, 36(4), pp. 347–363.

11. Abd El Hady F.K., and Hegazi A.G., (2002). "Egyptian Propolis: 2. Chemical composition, antiviral and antimicrobial activities of East Nile Delta Propolis," Zeitschrift fur Naturforschung C; 57 (3-4), pp. 386–394.

12. Park E.H., and Kahng J.H., (1999):"Suppressive effects of propolis in rat adjuvant arthritis,". Archives of Pharmacal Research; 22 (6), pp. 554–558.

13. Marquele F.D., Di Mambro V.M., Georgetti S.R., Casagrande R., Valim Y.M.L., and Fonseca M.J.V., (2005): "Assessment of the antioxidant activities of Brazilian extracts of propolis alone and in topical pharmaceutical formulations," Journal of Pharmaceutical and Biomedical Analysis; 39 (3-4), pp. 455–462.

14. Pari L. and Gnanasoundari M., (2006): "Influence of naringenin on oxytetracycline mediated oxidative damage in rat liver,". Basic and Clinical Pharmacology and Toxicology; 98 (5), pp. 456–461.

15. Salah K.B.H., Mahjoub M.A., Chaumont J.P., et al., (2006): "Chemical composition and in

vitro antifungal and antioxidant activity of the essential oil and methanolic extract of Teucrium sauvageiLe Houerou,". Natural Product Research; 20 (12), pp. 1089–1097.

16. Kanbur M., Eraslan G., and Silici S., (2009): "Antioxidant effect of propolis against exposure to propetamphos in rats. Ecotoxicology and Environmental Safety, 72 (3), pp. 909–915.

17. Hegazi A.G., Abd El Hady F.K., and Shalaby H.A., (2007): "An in vitro effect of propolis on adult worms of Fasciola gigantica," Veterinary Parasitology, 144 (3-4), pp. 279–286.

18. Fischer G., Cleff M.B., Dummer L.A. et al., (2007): "Adjuvant effect of green propolis on humoral immune response of bovines immunized with bovine herpesvirus type 5," Veterinary Immunology and Immunopathology, 116 (1-2), pp. 79–84.

19. Nassar S. A., Mohamed A. H., Soufy H., Nasr S. M., and Mahran K. M., (2012): "Effect of propolis as an immunostimulant in rabbits," The Scientific World Journal, Article ID 901516, 9 pages.

20. Ali B.H., and Blunden G., (2003): Pharmacological and toxicological properties of Nigella sativa. Phytother Res.;17(4):299-305.

21. Bhadauria M.; Nirala S. K. and Shukla, S., (2008): "Multiple treatment of propolis extract ameliorates carbon tetrachlo- ride induced liver injury in rats". Food and Chemical Toxicology; (46): 2703-2712.

22. El-Gharieb M., El-Masry T., Emara A., Hashem M., (2010): Potential hepatoprotective effects of vitamin E and Nigella sativa oil on hepatotoxicity induced by chronic exposure to malathion in human and male albino rats. Toxicol., and Environ. Chem. J, 92(2):391-407.

23. Goel A., Dani V., and Dhawan D. K., (2007): Zinc mediates normalization of hepatic drug metabolizing enzymes in Chlorpyrifos induced toxicity. Toxicol Letters., 169: 26-33.

24. Ellman, G.L., Courtney, K.D., Andres, J.r., and Featherstone, R.M., (1961): A new and rapid colorimetric measurement of

acetylcholinesterase activity. Biochem Pharmacol.; 7:88–95.

25. Bergmeyer H.U., (1963): Methods of enzymatic analysis. New York: Academic Press, 1963; 1-1063.

26. Wu A.H.B., and Bowers C.N. Jr, , (1982): Evaluation and comparison of immunoinhibition and immunoprecipitation methods for differentiating MB from BB and macro forms of creatine kinase isoenzymes in patients and healthy individuals. Clin Chem: 2017.

27. Christenson R.H., Duh S.H., Wu A.H., Smith A., Abel G., de Filippi C.R., et al., , (2010): Multi-center determination of galectin-3 assay performance characteristics anatomy of a novel assay for use in heart failure. Clin Biochem; 43:683–90.

28. Zhang S., Tang X., Tian J., Li C., Zhang G., W., and (2011): Jiang Zhang Z., Effect Cardioprotective of Sulphonated Formononetin on Acute Myocardial Infarction in Rats . Basic & Clinical Pharmacology & Toxicology, 108(6):390-5.

29. Lillie R.D., (1965): Histopathological technique and practical histochemistry, 3rd ed., Published by the Blakistar Division of McGraw-Hill Book Co., New York, Toronto, London.

30. Levesque R. SPSS., (2007): Programming and Data Management: A Guide for SPSS and SAS Users, Fourth Edition, SPSS Inc., Chicago III.

31. Uchendu C., Ambali S.F. and Ayo J.O., (2012): The organophosphate, chlorpyrifos, oxidative stress and the role of some antioxidants: A review. African J. Agric. Res., 7(18): 2720-28.

32. Slotkin T.A., Olivier C.A., and Seidler F.J., (2005): Critical periods for the role of oxidative stress in the developmental neurotoxicity of chlorpyrifos and terbutaline, alone or in combination. Brain Res. Dev. Brain Res. 157:172-80.

33. Christensen K.; Harper B.; Luukine B.; Buhl K.; and Stone D., (2009): "Chlorpyrifos Technical Fact Sheet". National Pesticide Information Center. 07-03.

34. Namba T., Nolte C.T., Jackrel J.J., et al., , (1971): Poisoning due to organophosphate insecticides. Acute and chronic manifestations. Amer J Med, 50:475-492.

35. Ma T., and Chambers J.E., (1994): Kinetic parameters of desulfuration and dearylation of parathion and chlorpyrifos by rat liver microsomes. Food Chem Toxico1, 32(8):763-767.

36. Huff R.A., Corcoran J.J., Anderson J.K., et al., (1994): Chlorpyrifos oxon binds directly to muscarinic receptors and inhibits CAMP accumulation in rat striatum. J Pharmacol Exp Ther 269:329-335.

37. Flaskos J., (2012): "The developmental neurotoxicity of organophosphorus insecticides: A direct role for the oxon metabolites". Toxicology Letters; 209 (1): 86–93.

38. Lotti, M., (2001): Clinical toxicology of anticholinesterase agents in humans. Handbook of Pesticide Toxicology, second ed., Academic Press, USA, pp: 1043.

39. Mansour S.A., and Mossa H.A.T., (2010): Oxidative damage, biochemical and histopathological alterations in rats exposed to chlorpyrifos and the antioxidant role of zinc, Pest. Biochem. Physiol. 96 (1) 14–23.

40. Fernandez V., Massa L., Quinones L., SimonGiavarotti K.A., Giavarotti L., D'Almeida V., Azzalis L.A., Junqueira V.B., Videla L.A. (2003): Effects of gammaexachlorocyclohexane and L-3,3>,5triiodothyronine on rat liver cytochrome P4502E1dependent activity and content in relation to microsomal superoxide radical generation. Biological Research; 36(3-4): 359-365.

41. El-Banna S.G., Attia A.M., Hafez A.M., and El-Kazaz S.M., (2009): Effect of garlic consumption on blood lipid and oxidant/antioxidant parameters in rat males exposed to chlorpyrifos. Slovak J. Anim. Sci. 42(3):111-117. **42. El-Kashoury A.A., and Tag El-Din H.A.,** (2010): Chlorpyrifos (from different sources): Effect on Testicular Biochemistry of Male Albino Rats. J. Am. Sci. 6(7):252-261.

43. Bebe F.N., and Panemangalore M., (2003): Exposure to low doses of endosulfan and chlorpyrifos modifies endogenous antioxidants in tissues of rats. J. Environ. Sci. Health Part B. 38:349-163.

44. Galvao J., Abreu J.A., Cruz T., Machado G.A.S., Niraldo P., Daugsch A., Moraes C.S., Fort P., Park Y.K. (2007): Biological therapy using Propolis as nutritional supplement in cancer treatment. International Journal of Cancer Research. 3(1):43-53.

45. Harris S.R., Panaro N.J., and Thorgeirsson U.P., (2000): Oxidative stress contributes to the anti-proliferative effects of flavone acetic acid on endothelial cells. Anticancer Res., 20(4):2249-2254.

46. Najafi M.F., Vahedy F., Seyyedin M., Jomehzadeh H.R.,Bozary K. (2007): Effect of the water extracts of Propolis on stimulation and inhibition of Different cells. Cytotechnology; 54(1):49-56.

47. Zhang, Z., Chang, Q., Zhu, M., Muang, Y., Ho,W.K.K., Chen, Z.Y., , (2001): Characterization of antioxidants present in hawthorn hurts. J Nutr Biochem; 12: 144-152.

48. Haq A., Abdullatif M., Lobo P.I., Khabar K.S., Sheth K.V., Sedairy S.T., (1995): Nigella sativa: effect on human lymphocytes and polymorphonuclear leukocyte phagocytic activity. Immunopharmacology; 30:147-155.

49. Mehmet K., Omer C., and Mustafa B. (2005): Hepatoprotective effects of Nigella sativa L and Urtica dioica L on lipid peroxidation, antioxidant enzyme systems and liver enzymes in carbon tetrachloride-treated rats. World J Gastroenterol;11(42):6684-6688.

50. Abbassy, M.A., El-Nawawy, A.S., and Tag El-Din, M.H., (1996): Toxicity and residues from feeding single oral dose of Chlorpyrifos and primiphos methyl to laying hens. Medicine Vet.

Faculty, Landbouww, Rijks Uni., Gent., 44:273-281.

51. Abd El-Aziz A. Diabb, El-Sayed A. Abd El-Aziz, Ahmed A.Hendawy, Mansour H. Zahra, and Reham Z.Hamza, (2012): Antioxidant Role of both Propolis and Ginseng against Neurotoxicity of Chlorpyrifos and Profenofos in Male rats. Life Science Journal; 9(3):987-1008.

52. Wang T., Zhao L., Liu M., Xie F., Ma X., Zhao P., Liu Y., Li J., Wang M., Yang Z., Zhang Y. (2014): Oral intake of hydrogen-rich water ameliorated chlorpyrifos-induced neurotoxicity in rats. Toxicology and Applied Pharmacology, 280:169–176.

53. Razavi M., Hosseinzadeh H., Imenshahidi M., Abnous K., and Sadat V.M., (2013): Crocin Restores Hypotensive Effect of Subchronic Administration of Diazinon in Rats. Iran J Basic Med Sci, 16 (1), 64-72.

54. Aiuto L.A., Pavlakis S.G., and Boxer R.A., (1993): Life-threatening organophosphateinduced delayed polyneuropathy in a child after accidental chlorpyrifos ingestion. J Pediatr, 122(4):658-660.

55. Etim O.E., Farombi E.O., Usoh I.F., and Akpan E.J. (2006): The protective effect of aloe vera juice on lindane induced hepatotoxcity and genotoxicity Pakistan. J. Pharmaceut. Sci., 19:337-340.

56. El-Kott A.F., Owayss A.A., (2008): Protective effects of propolis against the amitraz hepatotoxicity in mice. American Journal of Pharmacology and Toxicology; 3(5):402-408.

57. Sud'ina G.F., Mirzoeva O.K., Puskareva M.A., Korshunova G.A., Sumbatyan N.V., Varfolomeev S.D. (1993): Caffeic acid phenethyl ester as a lipooxygenase inhibitor with antioxidant properties. FEBS Lett., 329:21.

58. Newairy A.A., and Abdou H.M., (2013): Effect of Propolis consumption on hepatotoxicity and brain damage in male rats exposed to chlorpyrifos: African Journal of Biotechnology., 12(33), pp. 5232-5243. **59.** Burits, M. and F. Bucar, (2000). Antioxidant activity of Nigella sativa essential oil. Phytother. Res., 14(14): 323–328.

60. Jasprica D, Mornar A, Debelijak Z, Smolcic-Bubalo A, Medic- Saric M, Mayer L, Romic Z, Bucan K, Balog T, Sobocanec S, and Sverko V. (2007): In vivo study of propolis supplementation effects on anti-oxidative status and red blood cells. J. Ethnopharmacol, 110:548-554.

61. Fonseca Y.M., -Oliveira M., Vicentini F.T., Furtado N.A.J.C., Sousa J.P., Lucisano-Valim Y.M., and Fonsecno F., (2011): Evaluation of the potential of Bazlian propolis against UVinduced oxidative stress. Evidence-Based Complement. Alter. Med., 2011:1-8.

62. Yousef M.I., Esmail A.M., and Baghdadi H.H., (2004): Effect of isoflavones on reproductive performance, testosterone levels, lipid peroxidation and seminal plasma biochemistry of male rabbits. J. Environ. Sci. Health part B., 39:819-833.

63. Kanbura M., Eraslan G., and Silici S., (2009): Antioxidant effect of propolis against exposure to propetamphos in rats. Ecotoxicol. Environ Safety, 72:900-915.

Group		AChE	LDH (U/L)	CK-MB (U/L)	Gal-3	Troponin
		(U/L)			(ng/ml)	(pg/ml)
Group I	Mean ± SD	362.1±40.5	234.2±19.1	59.7±2.3	3.7±0.08	64.9±5.2
	%change					
Group II	Mean ±SD	356.4±5.0	251.1±11.3	56.9 ±12.3	3.6±1.55	58.3±11.5
	%change	-1.5%	7.2%	-4.6%	-7.6%	-10.1%
Group III	Mean ±SD	369.5±12.2	250.7±11.4	62.6±4.7	3.9±0.96	68.3±6.2
	%change	2.0%	7.0%	4.8%	5.4%	5.2%
Group VI	Mean ±SD	360.7±15.6	240.8±16.0	58.1±16.4	3.8±1.2	60.4±7.88
	%change	-0.3%	2.8%	-2.6%	2.7%	-6.9%
Group V	Mean ± SD	378.7±13.4	255.5±12.6	64.7±7.5	4.0±0.15	70.6±4.7
	%change	4.5%	9.0%	8.3%	8.1%	8.7%
Group VI	Mean ±SD	154.2±5.0 ^a	3498.7±239.9	226.1±12.3 ^a	18.3±1.55 ^a	276.7±11.55
			а			а
	%change	-57.4%	1393.8%	278.7%	394.6%	326.3%
Group	Mean ±SD	225±12.2 ^b	1785.7±171.4	117.4±7.5 ^ь	10.24±0.96	199.3±6.2 ^b
VII			b		b	
	%change	45.9%	-48.9%	-48.1%	-44.0%	-27.9%
Group	Mean ±SD	199.0±6.6 ^b	2738.5±255.1	158.1±16.4 ^b	11.6±1.2 ^b	232.1±7.88
VIII			b			b
	%change	29.1%	-21.7%	-30.1%	-36.6%	-16.1%
Group IX	Mean ± SD	278.1±19.3	493.6±56.0 ^b	82.6±4.7 ^b	4.2±0.15 ^b	94.6±4.7 ^b
		b				
	%change	80.4%	-85.8%	-63.5%	-77.0%	-65.8%

Table (1): Biochemical markers in all studied groups:

[^a: The mean difference at p<0.05, group compared to control normal group; ^b: The mean difference at p<0.05, groups compared to CPF treated "VI" group].

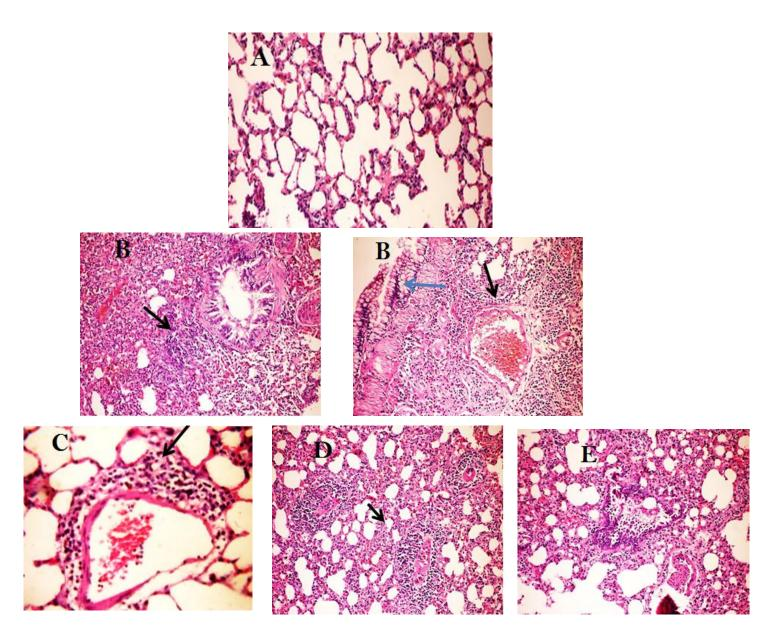

Fig. (I): (A): Photomicrograph of Normal control group "I" Lung showing Apparently normal tissue. *(B):* CPF treated group "VI" Lung showing bronchopneumonia represented by severe bronchial and interstitial inflammatory reaction, interstitial perivascular mononuclear cells infiltrations. Also, Lung showing severe bronchitis (blue arrow), and peribronchitis (black arrow). *(C):* CPF+ Propolis treated group "VII" Lung showing interstitial perivascular mononuclear cells infiltrations (arrow). *(D):* CPF + *Nigella Sativa* treated group "VII" Lung showing bronchopneumonia with bronchial obliteration (arrow). *(E):* CPF + *Propolis* + *Nigella Sativa* treated group "IX" Lung showing mild interstitial perivascular (arrow). *(H&E X 400)*

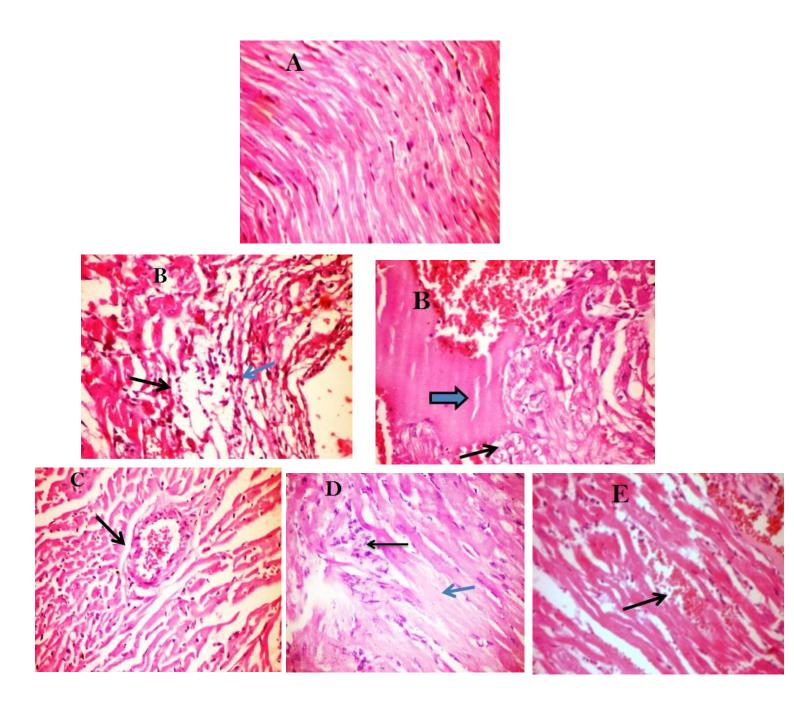

Fig. (II): (A): Photomicrograph of Normal control group "I" heart tissues showing Heart showing normal myocardial muscles. (B): CPF treated group "VI" Heart showing sever myocardial necrosis (blue arrow), with leucocytic cells infiltration (black arrow). Also, muscular hyalinosis (blue arrow), edema (black arrow), and hemorrhage (arrow head). (C): CPF+ Propolis treated group "VII" Heart showing congested blood vessel (arrow). (D): CPF + Nigella Sativa treated group "VII" heart showed minute areas of leucocytic cells infiltration (arrow). (E): CPF + Propolis + Nigella Sativa treated group "IX" heart appeared normal arrangement of cardiac muscles with hemorrhage (black arrow). (H&E X 400).